


Magnetic resonance lymphangiography in group I paediatric pulmonary arterial hypertension

Ernesto Juaneda¹ , Danilo Catalfamo², Juan P. Fregapani², Alejandro Peirone³, Ignacio Juaneda³, Cristian Kreutzer⁴ and Sergio Lucino²

¹Hospital de Niños, Hospital Privado Universitario and Instituto Oulton-Catholic University of Córdoba, Córdoba, Argentina; ²Instituto Oulton, Catholic University of Córdoba, Córdoba, Argentina; ³Hospital de Niños and Hospital Privado Universitario de Córdoba, Córdoba, Argentina; ⁴Hospital Universitario Austral, Buenos Aires, Argentina

Abstract

Pulmonary hypertension could have thoracic lymphatic abnormalities caused by right ventricular failure. Since there is no description of such abnormalities, the purpose of this study was to investigate them with magnetic resonance. Prospective review magnetic resonance T2-weighted lymphangiography was performed between January 2017 and October 2019 through quantitative thoracic duct diameter, diameter index and qualitative lymphatic abnormalities types: 1 – little or none abnormalities, 2 – abnormalities in supraclavicular region, 3 – abnormalities extending into the mediastinum and 4 – abnormalities extending into the lung. Five patients with group I pulmonary arterial hypertension participated in this study. The mean age was 12.44 ± 4.92 years, three male and two female. The quantitative analysis yielded the following results: mean thoracic duct diameter of 2.92 ± 0.16 mm and thoracic duct index 2.28 ± 1.03 mm/m². Qualitative lymphangiography abnormalities were type 1 in three patients, type 2 in one, all with low-risk determinants, and type 3 in one with high-risk determinants and right ventricular failure. Magnetic resonance T2-weighted lymphangiography in group I paediatric pulmonary arterial hypertension allowed for the identification of the thoracic duct, which was used to perform both quantitative and qualitative analysis of thoracic lymphatic abnormalities, in particular when increased high-risk determinants and right ventricular failure were present. These features represent an extracardiac finding useful to understand systemic venous congestion impact on lymphatic system.

Keywords

thoracic duct, lymphatic abnormalities, pulmonary arterial hypertension

Date received: 2 March 2021; accepted: 4 March 2021

Pulmonary Circulation 2021; 11(2) 1–4

DOI: 10.1177/20458940211004777

Case report

Five paediatric patients with confirmed pulmonary arterial hypertension (PAH) were consecutively scanned with magnetic resonance T2-weighted lymphangiography for a period of 2 years and 10 months between January 2017 and October 2019, after Ethical Committee approval and informed consent forms collected.^{1,2} The purpose of such scanning was to describe thoracic duct (TD) and lymphatic abnormalities through T2-weighted cardiac magnetic resonance (CMR) lymphangiography with quantitative and qualitative data. Three patients were male and two female with mean age of 12.44 ± 4.92 (6.7–19) years. Three had idiopathic PAH, one was diagnosed with hereditary/familial PAH and one had PAH congenital heart disease (CHD) with persistent PAH after patent ductus arteriosus surgical

repair. We reviewed existing clinical data including paediatric Functional Class (FC), six-minute walk test (6MWT), n-terminal pro-b-type natriuretic peptide, specific pulmonary hypertension (PH) treatment and risk determinants.^{1,3} Two patients had paediatric FC I, two had FC II and one FC IIIb. All except one completed the 6MWT with a mean of 522.75 ± 133.75 m. The patient who could not perform the 6MWT was due to dyspnoea. The mean values for the other measures were: 482.6 ± 720.4 pg/ml for NT-pro BNP, 52 ± 13.84 mmHg for cardiac catheterization (CC) pulmonary

Corresponding author:

Ernesto Juaneda, Obispo Trejo 1149 1st "D", 5000 Córdoba, Argentina.
Email: juanedaernesto@gmail.com



Creative Commons Non Commercial CC BY-NC: This article is distributed under the terms of the Creative Commons Attribution-NonCommercial 4.0 License (<http://www.creativecommons.org/licenses/by-nc/4.0/>) which permits non-commercial use, reproduction and distribution of the work without further permission provided the original work is attributed as specified on the SAGE and Open Access pages (<https://us.sagepub.com/en-us/nam/open-access-at-sage>).

© The Author(s) 2021
Article reuse guidelines:
sagepub.com/journals-permissions
journals.sagepub.com/home/pul



artery pressure and 9.82 ± 3.29 WU.m² for Pulmonary Vascular Resistant Index. All patients had specific pulmonary artery hypertension treatment according to risk determinants.

Acquisition of CMR images was performed on a 3-Tesla scanner (Siemens Magnetom Spectra – Erlanger, Germany), with a six-channel body coil, with ECG gating and respiratory navigator, without sedation/general anaesthesia or external contrast agent enhancement. One patient, on subcutaneous treprostinil, required pump disconnection while performing CMR. Image acquisition started with T1-weighted anatomical thoracic orthogonal planes followed by coronal lymphangiography acquisition T2-weighted space steer sequence with respiratory navigator that enabled free breathing, repetition time/echo time 2500/650 ms, flip angle of 140° and voxel size of $1.1 \times 1.1 \times 1.4$ mm for TD acquisition imaging in 4–6 min.² Finally, True FISP sequence real time cineangiography (GRAPPA, Siemens) was used to obtain right ventricle (RV) and left ventricle (LV) ejection fraction through two-dimensional reoriented short axis multi-sections.⁴ This methodology allowed us to perform CMR without breath hold, anaesthesia or external contrast enhancement on these fragile PAH paediatric patients.

Post-processing, CMR was performed on a dedicated workstation (SyngoMR-Argus, Siemens) with a 1280-pixel-square-inch-resolution screen according to recommended report standardization.⁵ The CMR T2 lymphangiography TD quantification was done through major intensity projection (2D MIP) diameter (mm) and indexed to surface area (mm/m²) on magnified image of three average measurements at thoracic vertebra 1 or 2 level. Means and standard

deviations were calculated and yielded the following values as shown on Table 1. The CMR T2 lymphangiography 2D MIP mean TD diameter was 2.92 ± 0.16 mm and the mean TD index was 2.28 ± 1.03 mm/m². Qualitative analysis was performed through three-dimensional volume rendered (3D VR) lymphatic reconstruction in order to establish lymphatic abnormality type: Type 1 – little or none, Type 2 – in supraclavicular region, Type 3 – extending into the mediastinum and Type 4 – extending into the lung.² The qualitative 3D VR abnormalities were Type 1 in three patients, Type 2 in one and Type 3 in one (Table 1). CMR real-time cineangiography mean RV ejection fraction was $56.6 \pm 9.02\%$ and the mean LV ejection fraction was $64.2 \pm 8.35\%$ as shown on Table 1 as well. CMR T2 lymphatic abnormality Type 3 was present in the patient with increased NT-pro BNP, and 40% RV ejection fraction as part of high risk determinants (Fig. 1). These findings could be attributed to RV failure. The quantitative and qualitative analyses were performed by one CMR specialist (E.J., 24 years of experience). Limitations of this study are small number of patients due to low incidence of PAH in paediatric population and lack of genetic study.

Discussion

Imaging PH modalities include chest radiography, echocardiography, nuclear medicine, computed tomography, CMR and CC angiography.^{6–8} CMR has evolved into a gold standard of non-invasive imaging tool in cardiovascular medicine, especially for visualizing and quantifying heart anatomy, volume, function and myocardial tissue characterization.⁶ CMR T2-weighted lymphatic abnormalities were initially described after Fontan/Kreutzer

Table 1. PAH patients demographics and CMR results.

Age y	Sex	Diagnosis	FC	6MWT, m	Pro-BNP pg/ml	mPAP mmHg	PVRI WU.m ²	CMR							
								CC		EF %					
								TD mm	TD mm/m ²	Type	RV	LV	T	R	
12	F	HPAH	II	545	47	74	15.5	3.0	2.5	I	60	74	S, B	L	
19	M	IPAH	I	643	21	42	10.6	3.0	1.7	I	66	72	Ta, A	L	
6.7	F	IPAH	IIIb	...	1887	51	6.8	3.0	4.2	3	40	60	S, B, Tr	H	
17	M	IPAH	I	571	15	34	9.9	2.6	1.4	I	55	64	S, B	L	
7.5	M	PAH	II	332	443	59	6.3	3.0	1.6	2	62	51	S, B, I	L	
CHD op.															
12.44 ± 4.92				522.75 ± 133.7	482.6 ± 720.4	52 ± 13.84	9.82 ± 3.29	2.92 ± 0.16	2.28 ± 1.03		56.6 ± 9.02	64.2 ± 8.3			

y: years; M: male; F: female; HPAH: hereditary/familial pulmonary arterial hypertension; IPAH: idiopathic pulmonary arterial hypertension; PAH CHD op: persistent pulmonary arterial hypertension after congenital heart disease operated; FC: Paediatric Functional Class; 6MWT: 6 minute walk test; BNP: n-terminal pro-b-type natriuretic peptide; CC: cardiac catheterization; mPAP: mean pulmonary artery pressure; WU.m²: Woods Units.meter square; PVRI: pulmonary vascular resistance index; CMR: cardiac magnetic resonance; TD: thoracic duct diameter and diameter index; Type: abnormality Type; EF %: ejection fraction percentage; RV: right ventricle; LV: left ventricle; T: specific pulmonary hypertension treatment; S: sildenafil; B: Bosentan; Ta: Tadalafil; A: Ambrisentan; Tr: Treprostinil; I: Iloprost; R: determinants of paediatric pulmonary arterial hypertension risk; L: low; H: high.

Note: Bottom line numbers represent mean ± standard deviation.

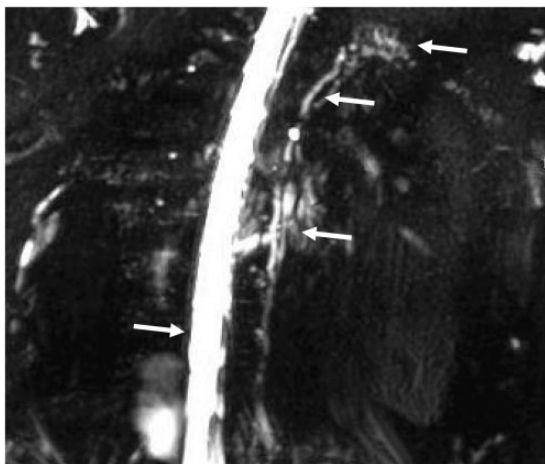

Fig. 1. Thoracic coronal section with sagittal angulation of T2-weighted lymphangiography, 3D volume rendered (VR) qualitative lymphatic abnormality Type 3 with lymphangiectasia on left supraclavicular area (left upper horizontal arrow), thoracic duct (left middle horizontal arrow), mediastinal lymphangiectasia (left bottom horizontal arrow) and spine (right bottom horizontal arrow). This image corresponds to a 6.7-year-old female patient with IPAH, FC IIIb, unable to perform 6MWT, NT pro-BNP 1887 pg/ml, mPAP 51 mmHg, PVRI 6.8 WU.m², TD diameter 3 mm, TD index 4 mm/m², RV EF 40%, on sildenafil, bosentan and subcutaneous treprostinil, with high severity risk determinants and RV failure.

cavopulmonary anastomosis, and recently, CMR T2 lymphangiography proved its utility before that procedure if a lymphatic Hraska decompression was necessary when lymphatic abnormality Type III or IV were present.^{2,9}

PAH patients have RV afterload chronically increased and are at risk of developing RV failure. When RV failure occurs, right atrium and systemic venous pressure increases. As TD drains into systemic left jugular subclavian vein, patients with PAH with high-risk determinants and RV failure may have lymphatic abnormality not previously described with CMR T2 lymphangiography.

Conclusions

Magnetic resonance T2-weighted lymphangiography in group 1 paediatric PAH allowed for the identification of the TD, which was used to perform both quantitative and qualitative analyses of thoracic lymphatic abnormalities, in particular when increased high-risk determinants and RV failure were present. These features represent an additional extra cardiac finding useful to understand systemic venous congestion impact on the lymphatic system.

Consent to participate

Written informed consent to participate was obtained in all patients.

Consent to publish case report

All authors signed a consent for publication.

Conflict of interest

The author(s) declare that there is no conflict of interest.

Ethical approval

Local Institutional Ethic and Research Committee of Child and Adults statement accepted this research protocol due to the characteristic of this study (observational and prospective).

Guarantor

Not applicable.

Author contribution

E.J.: study conception, design, analysis, interpretation of data and drafting of manuscript; D.C. and J.P.F.: acquisition of data; A.P., I.J., C.K. and S.L.: critical revision; all authors approved the final version of the manuscript.


Funding

This research received no specific grant from any funding agency in the public, commercial, or not-for-profit sectors.

Acknowledgements

The authors are indebted to Maria del Mar Ferrer for her valuable references assistance during COVID-19 outbreak.

ORCID iD

Ernesto Juaneda  <https://orcid.org/0000-0002-8939-1153>

References

- Rosenzweig EB, Abman SH, Adatia I, et al. Paediatric pulmonary arterial hypertension: updates on definition, classification, diagnostics and management. *Eur Respir J*. Epub ahead of print 24 January 2019. DOI: 10.1183/13993003.01916-2018.
- Dori Y, Keller MS, Fogel M, et al. MRI of lymphatic abnormalities after functional single ventricle palliation surgery. *AJR* 2014; 203: 426–431.
- Lammer AE, Adatia I, del Cerro MJ, et al. Functional classification of pulmonary hypertension in children: report from the PVRI pediatric taskforce, Panama 2011. *Pulm Circ* 2011; 1: 281–285.
- Muthurangu V, Lurz P, Critchely JD, et al. Real-time assessment of right and left ventricular volumes and function in patients with congenital heart disease by using high spatiotemporal resolution radial k-t SENSE1. *Radiology* 2008; 248: 782–791.
- Schulz-Menger J, Bluemke DA, Bremerich J, et al. Standardized image interpretation and postprocessing in cardiovascular magnetic resonance – 2020 update Society for Cardiovascular Magnetic Resonance (SCMR): Board of Trustees Task Force on Standardized Post-Processing. *J Cardiovasc Magn Reson* 2020; 19: 1–22.
- Kiely DG, Levin DL, Hausson PM, et al. A. Statement on imaging and pulmonary hypertension from the Pulmonary Vascular Research Institute (PVRI). *Pulm Circ* 2019; 9: 1–32.
- Latus H, Kuehne T, Beerbaum P, et al. Cardiac MR and CT imaging in children with suspected or confirmed pulmonary hypertension/pulmonary hypertensive vascular disease. *Expert*

- consensus statement on the diagnosis and treatment of paediatric pulmonary hypertension. The European Paediatric Pulmonary Vascular Disease Network, endorsed by ISHLT and DGPK. *Heart* 2016; 102: ii30–ii35.
8. del Cerro MJ, Moledina S, Haworth SG, et al. Cardiac catheterization in children with pulmonary hypertensive vascular disease: consensus statement from the Pulmonary Vascular Research Institute, Pediatric and Congenital Heart Disease Task Forces. *Pulm Circ* 2016; 6: 118–125.
9. Kreutzer C, Klinger DA, Chiostrì B, et al. Lymphatic decompression concomitant with Fontan/Kreutzer procedure: early experience. *World J Pediatr Congenit Heart Surg* 2020; 11: 284–292.